Embryon XX

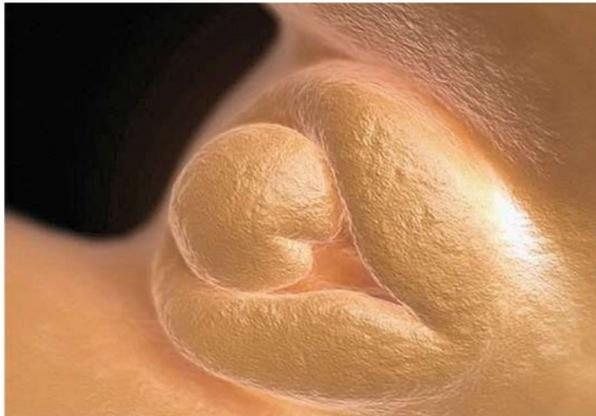

Embryon XY

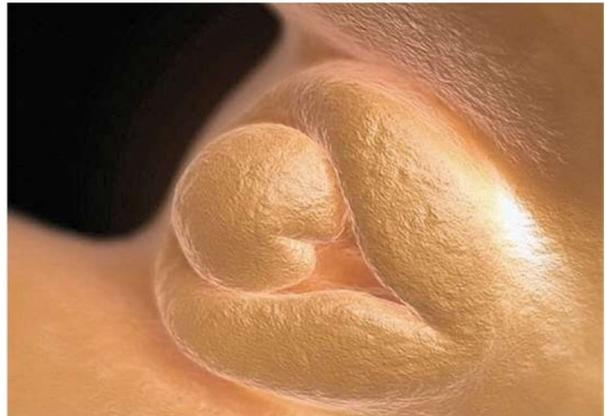

observation de l'appareil urogénital d'un embryon humain avant sept semaines

Embryon XX

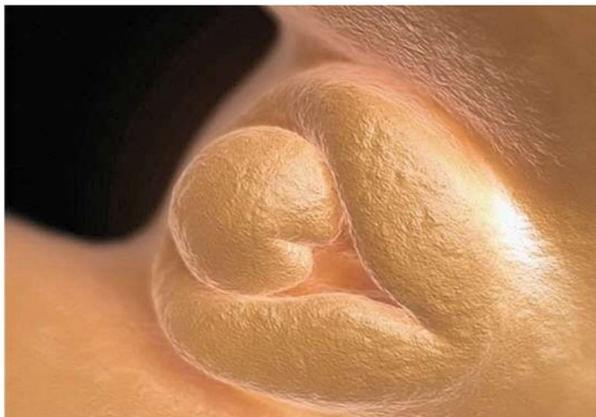

Embryon XY

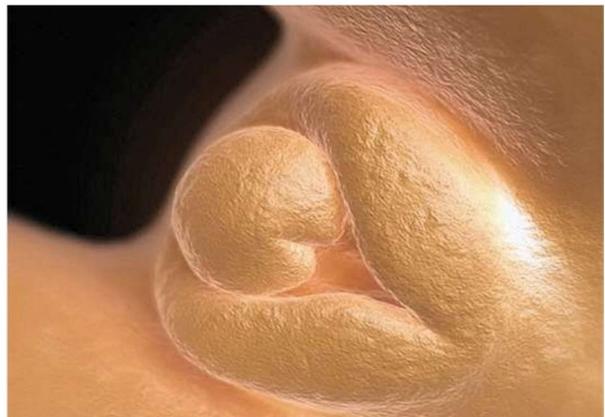

observation de l'appareil urogénital d'un embryon humain avant sept semaines

Embryon XX



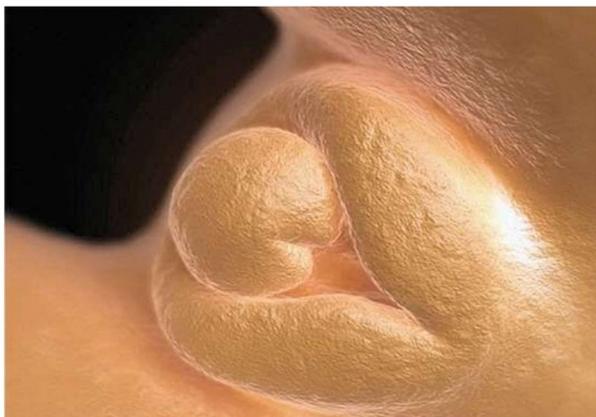

Embryon XY



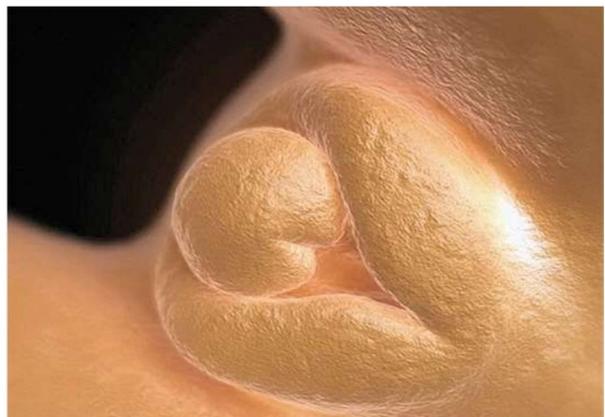

observation de l'appareil urogénital d'un embryon humain avant sept semaines